

**Large composite restoration with Ribbond reinforcement.**



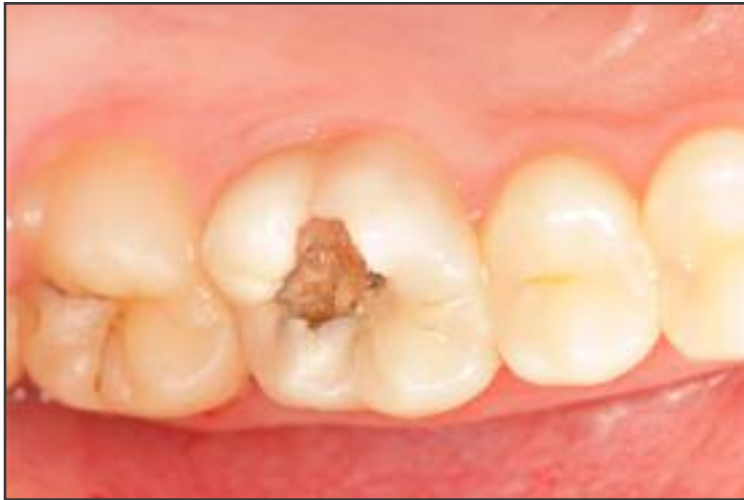

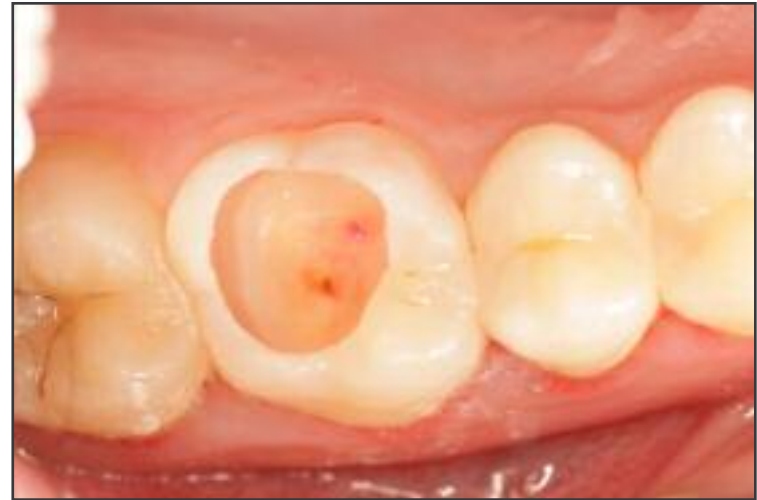

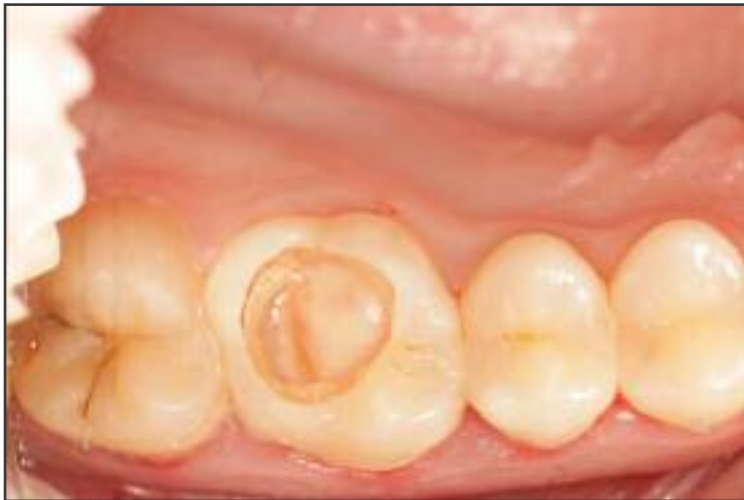

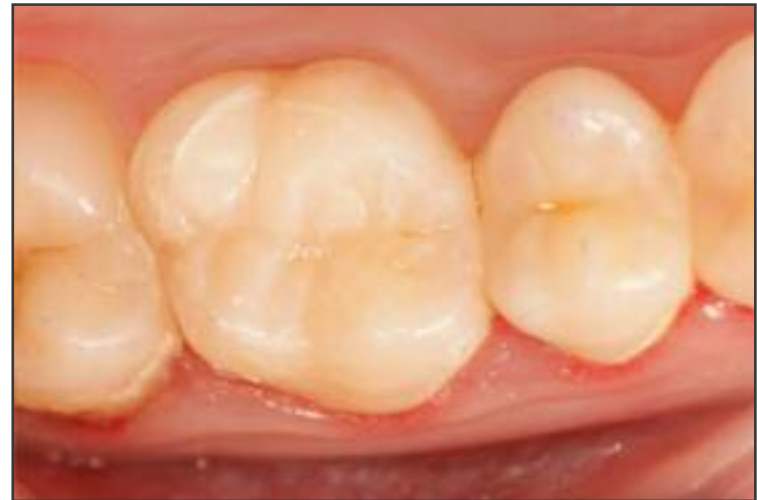

*Case and photos courtesy of John Gammichia DMD FAGD*